

FIG. 25 — *Tiorba.*

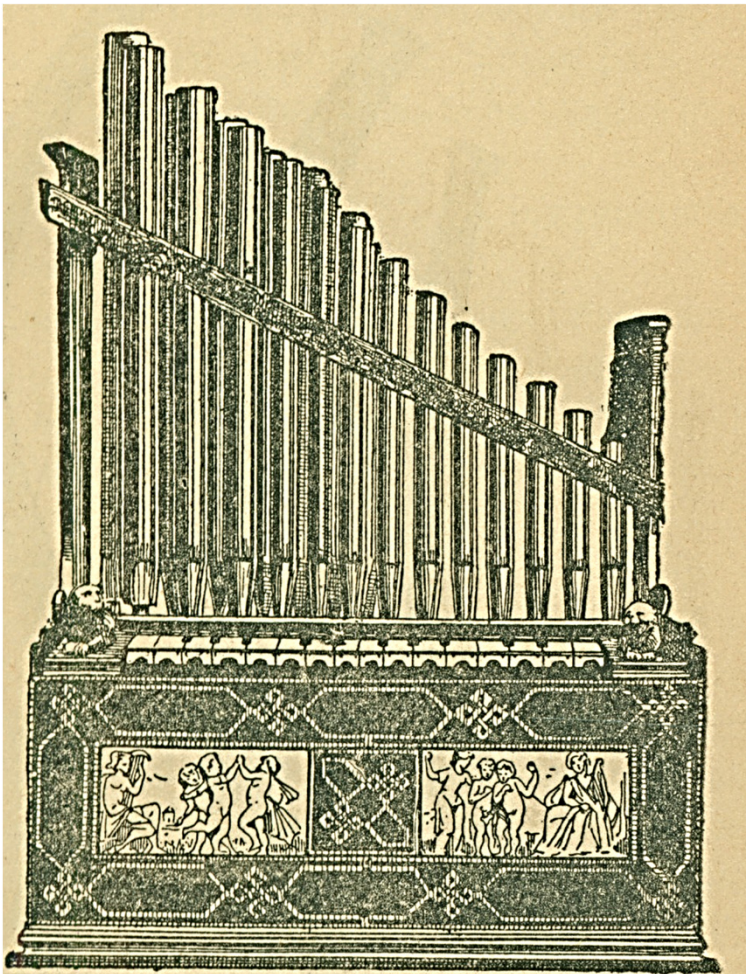

FIG. 30. — *Organo portatíl.*

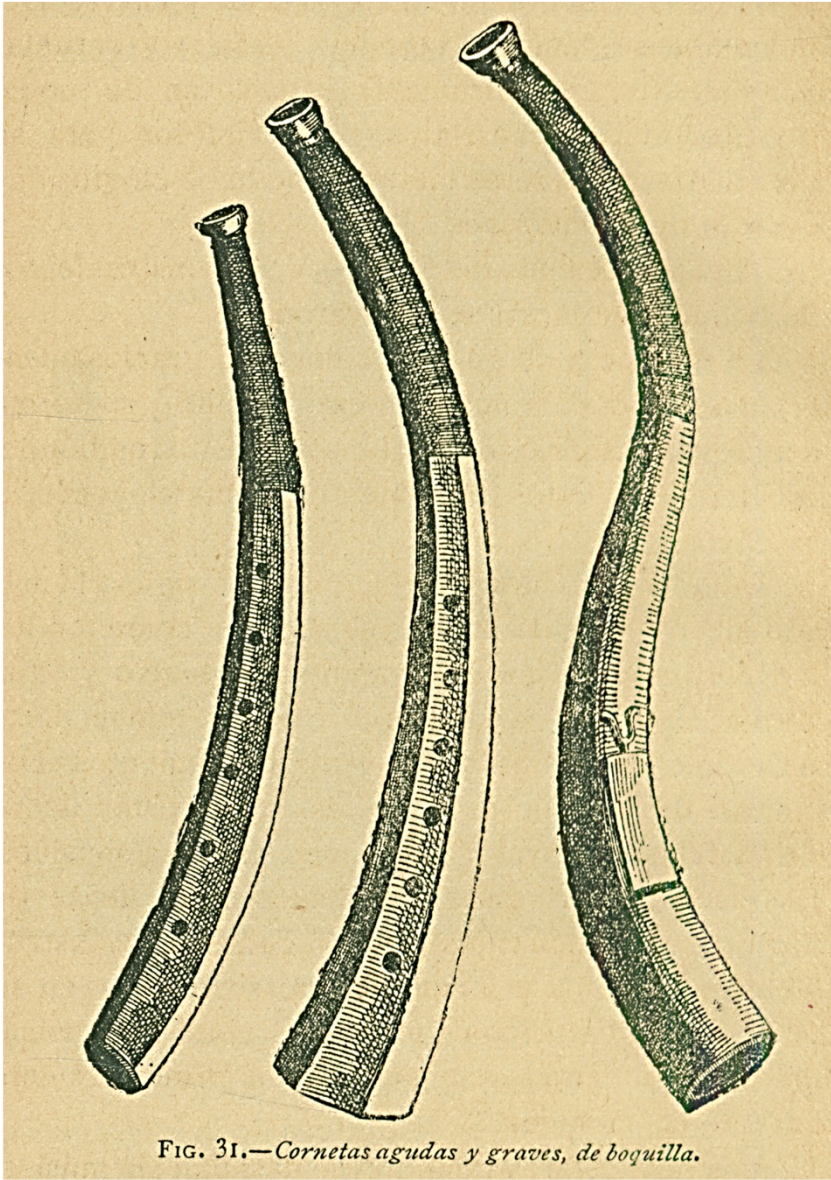

FIG. 31.—Cornetas agudas y graves, de boquilla.

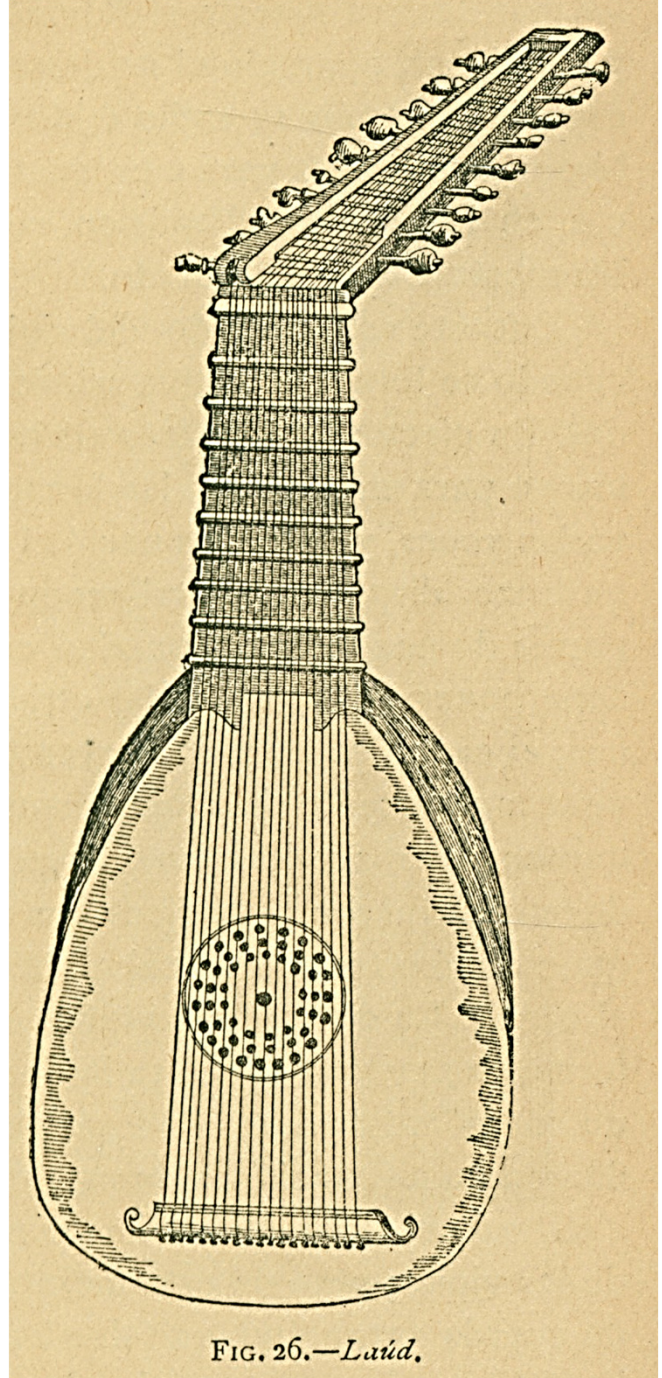

FIG. 26.—Laut.



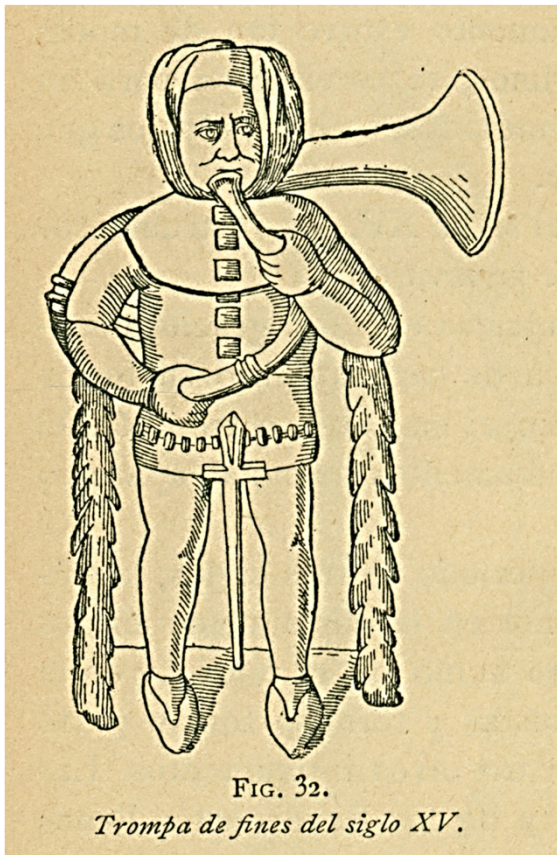

FIG. 32.

Trompa de fines del siglo XV.